



J. GIRON – P. FAJADET

Femme de 43 ans

Longue histoire “asiatique”

Dyspnée inspiratoire et paroxystique



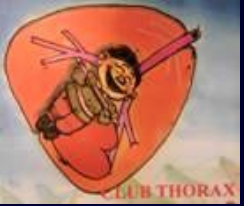

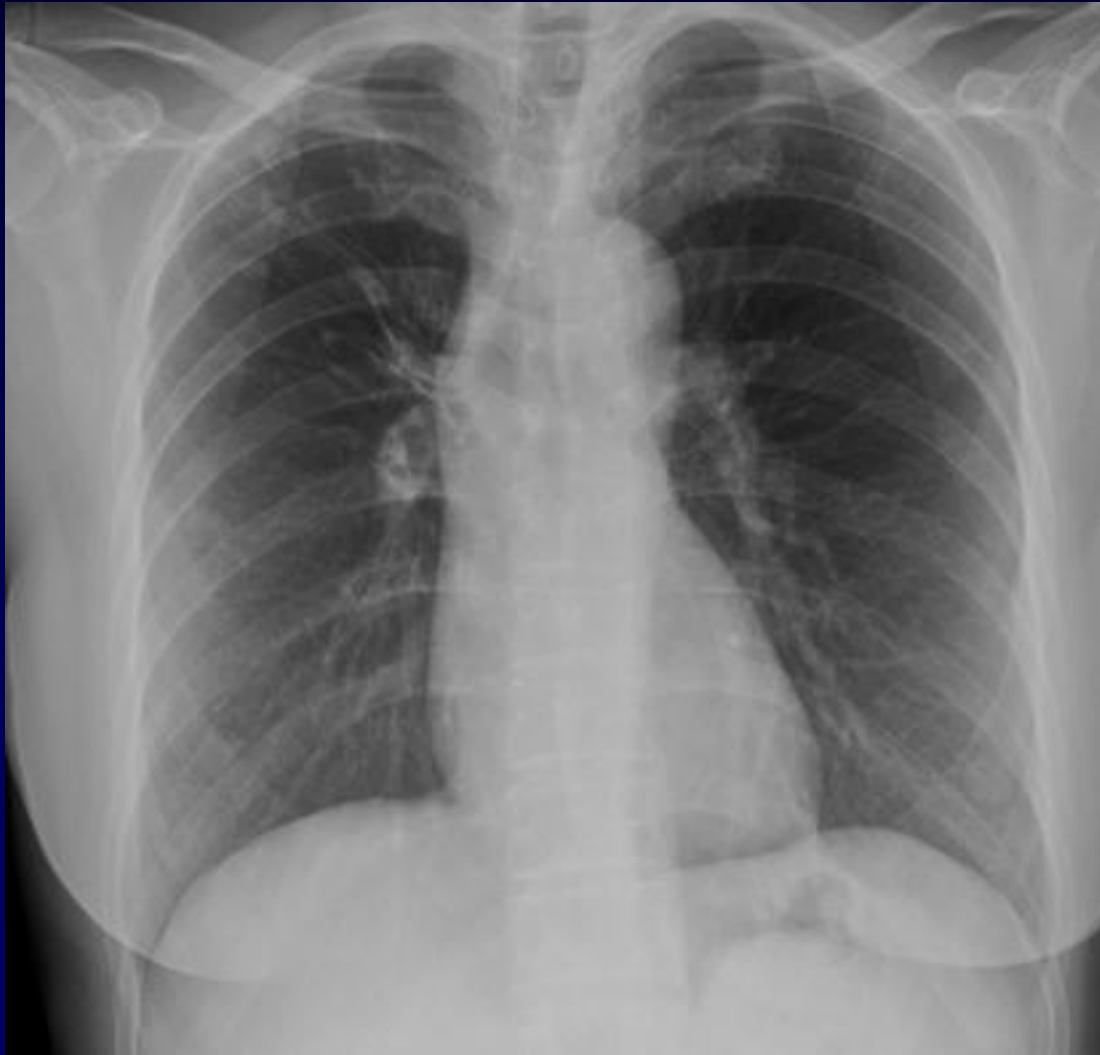

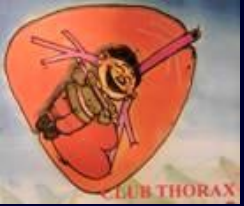

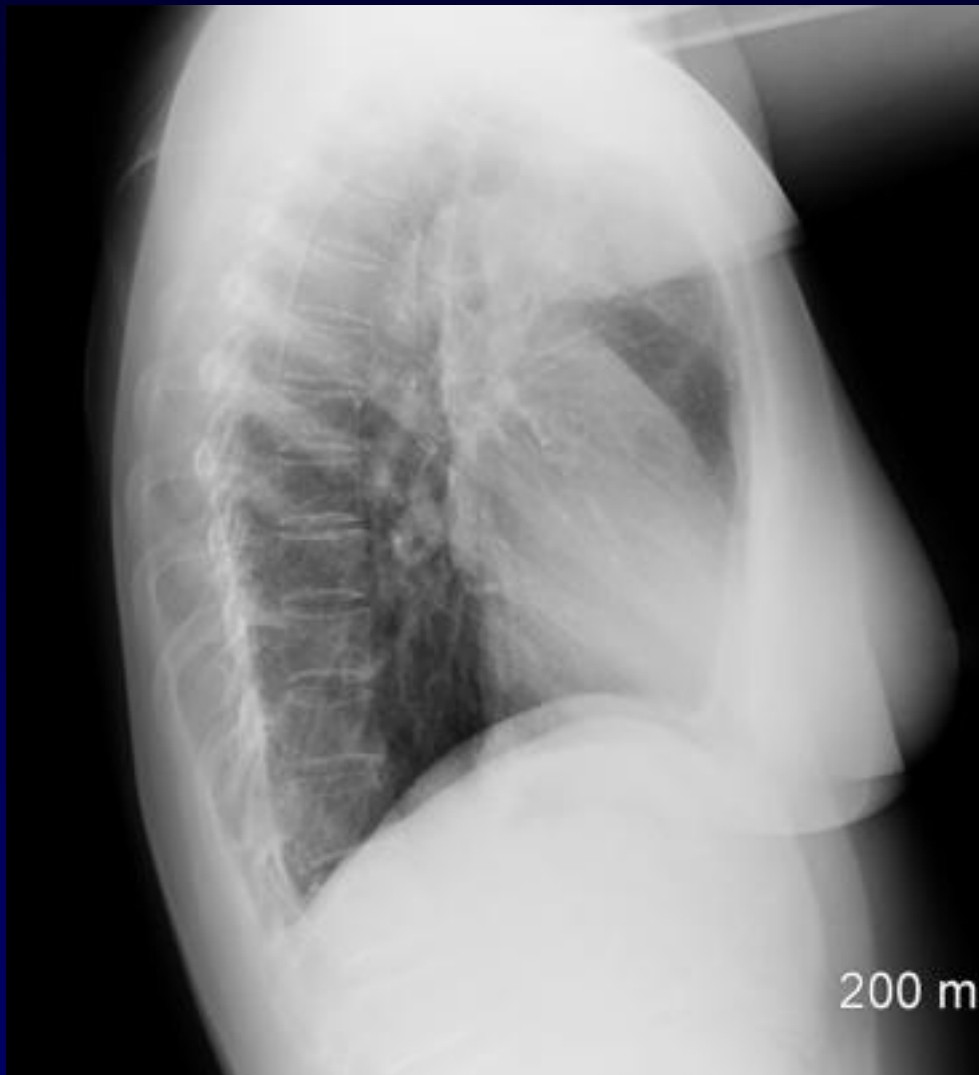

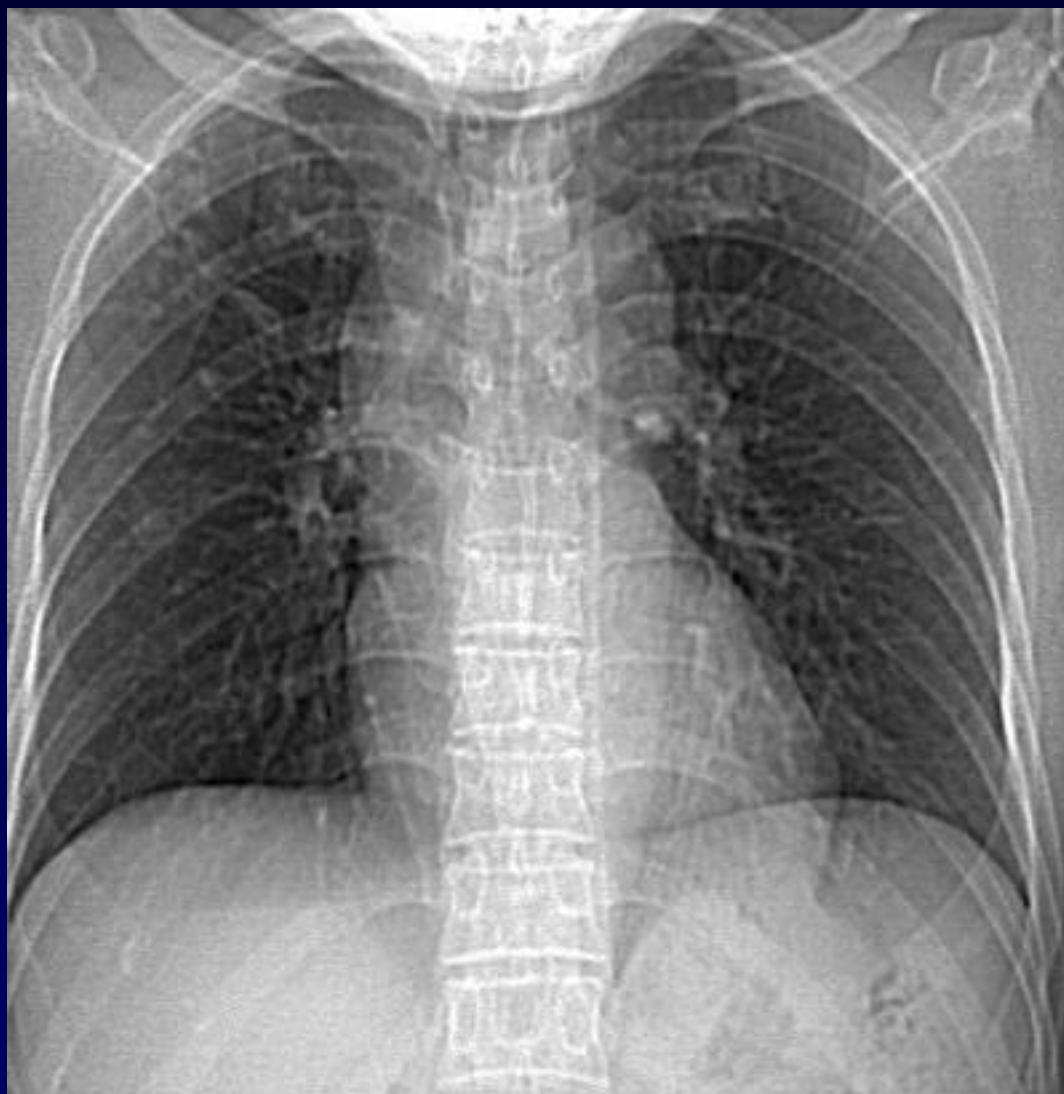

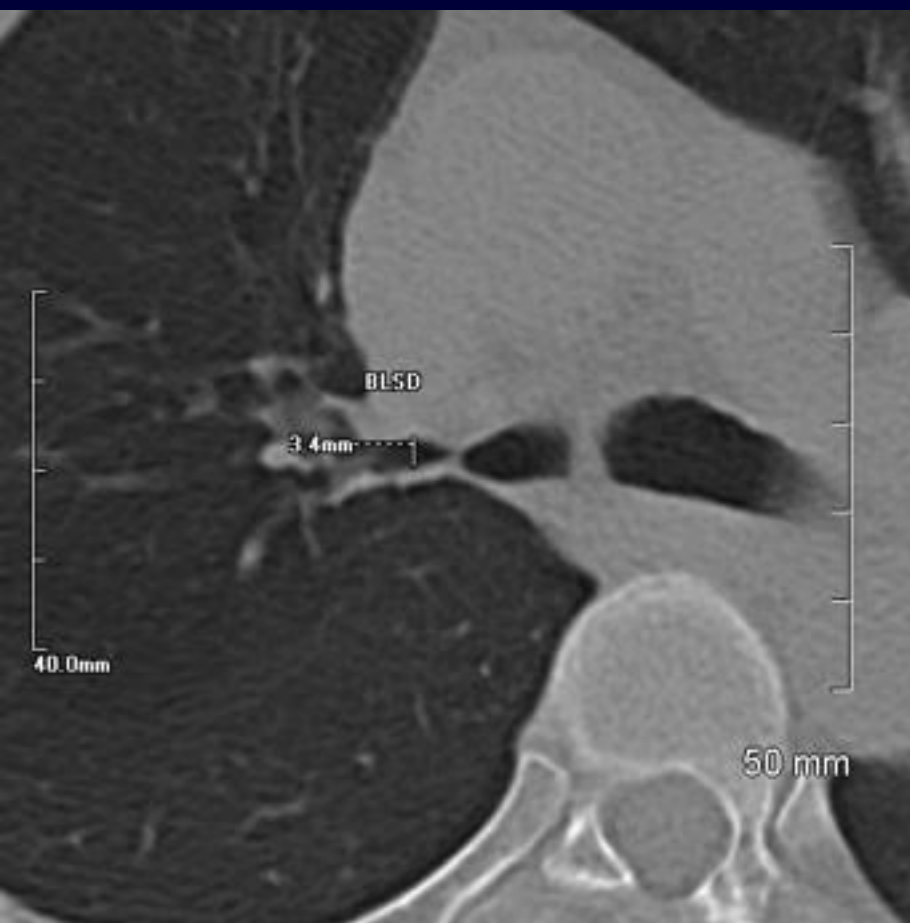

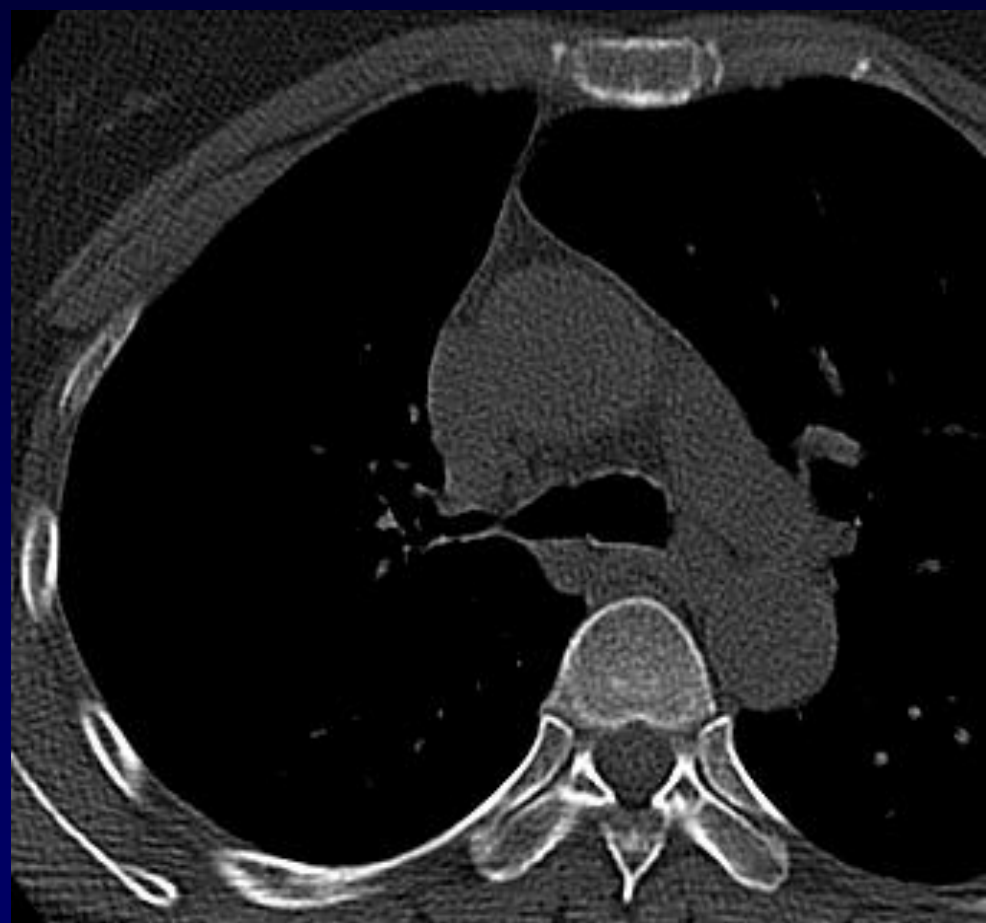

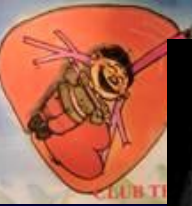

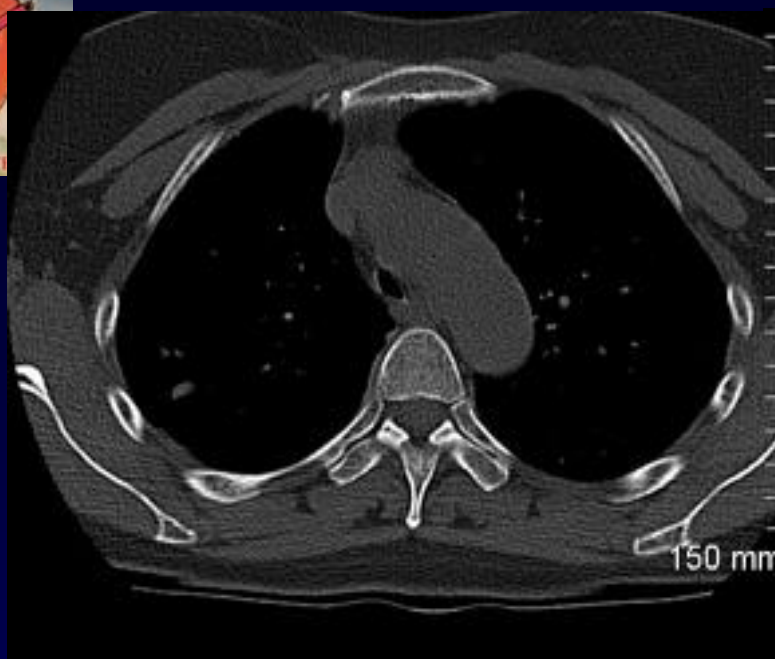

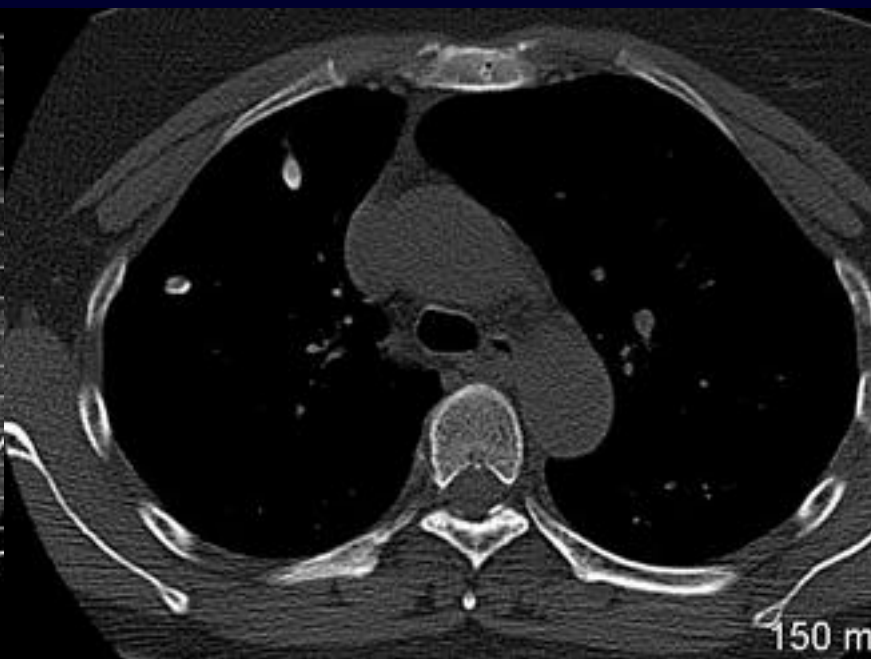

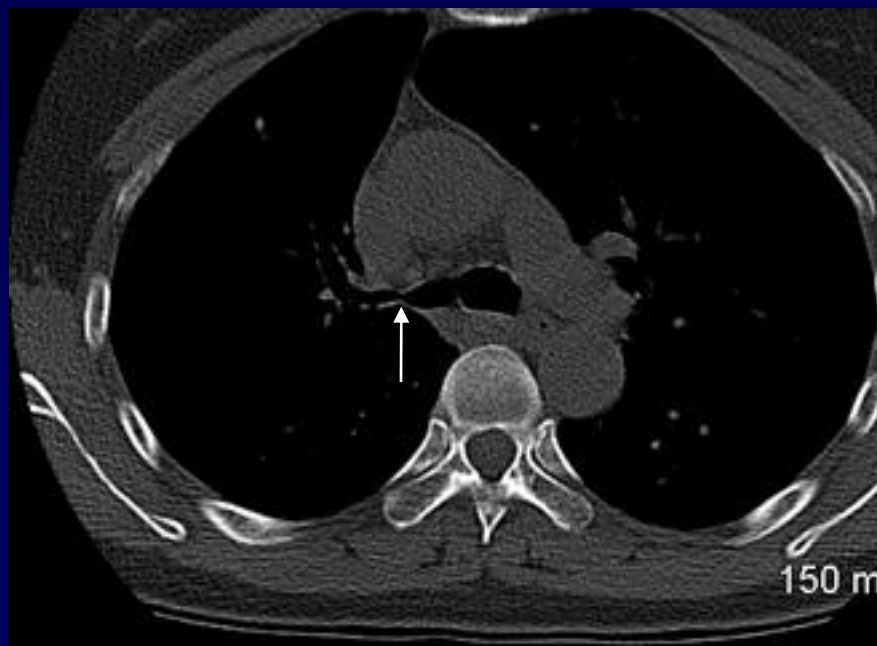

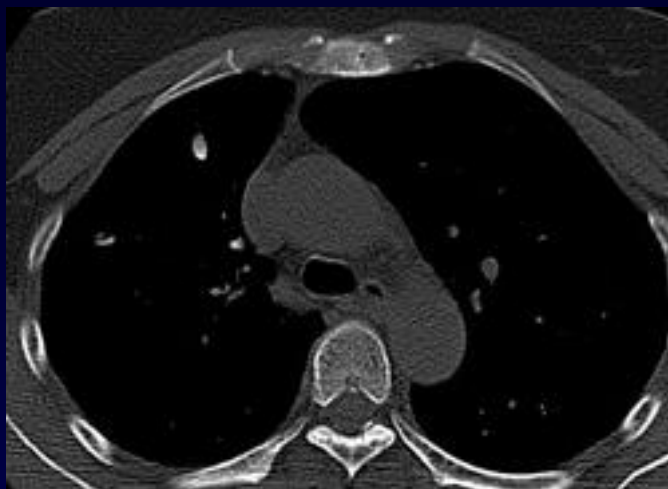

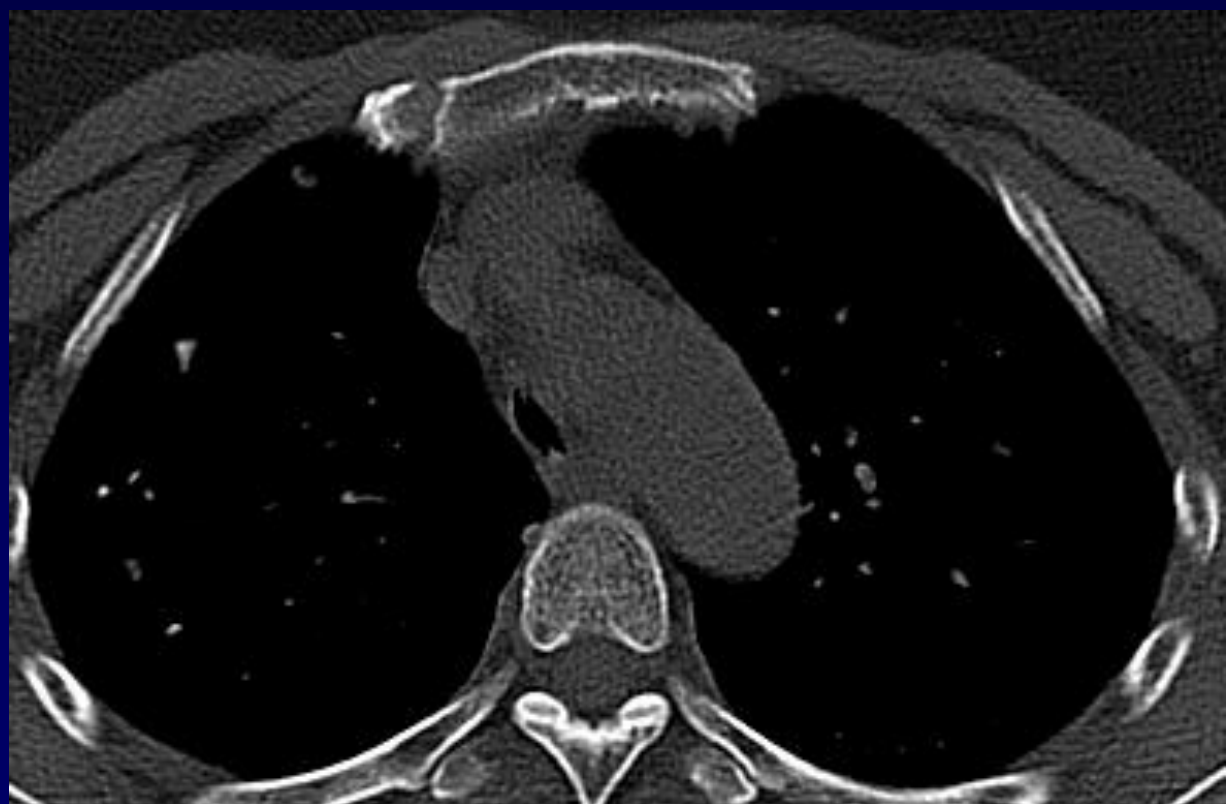

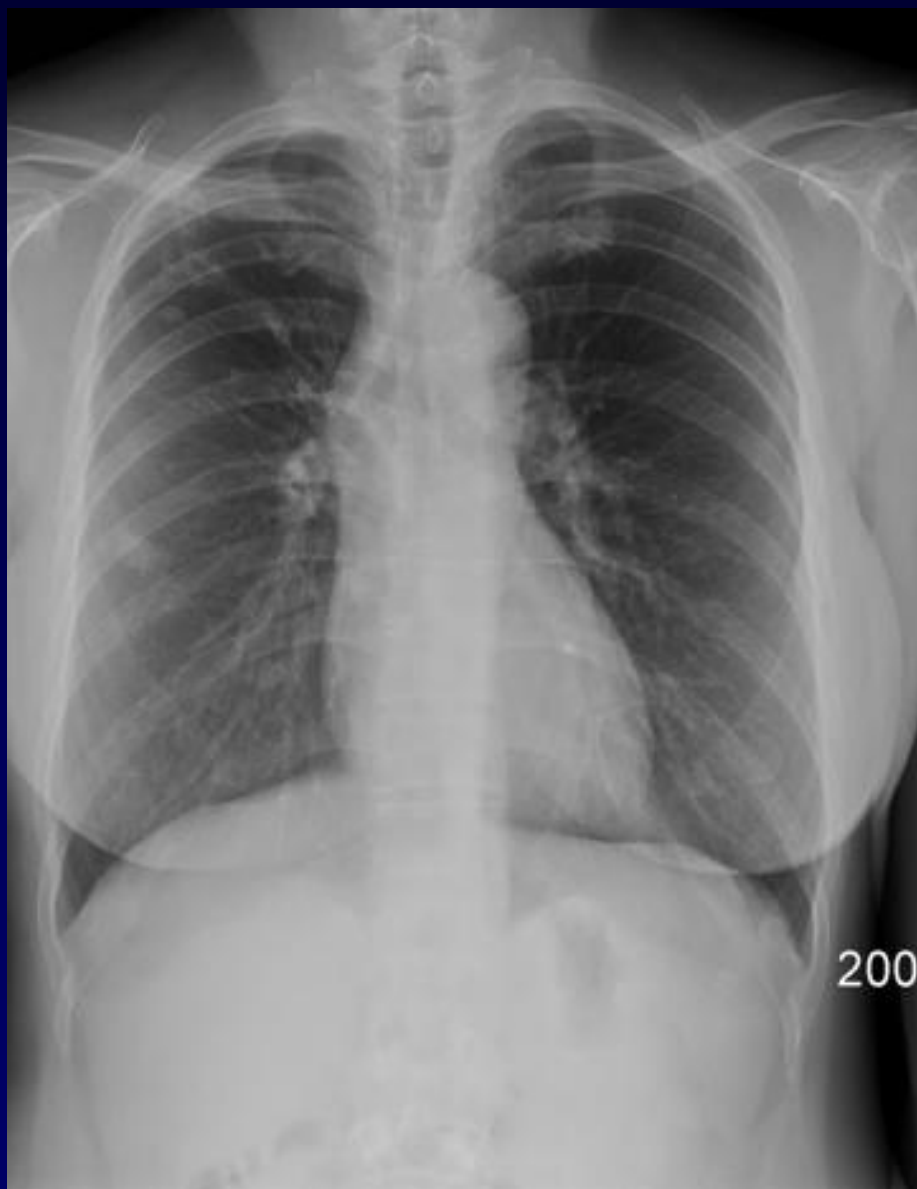

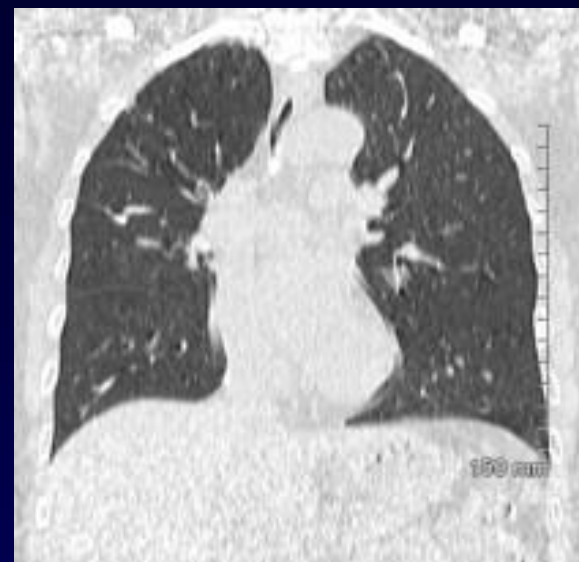

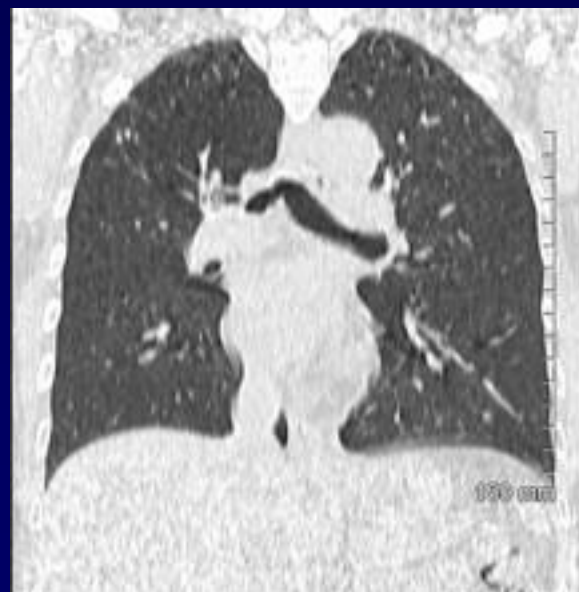



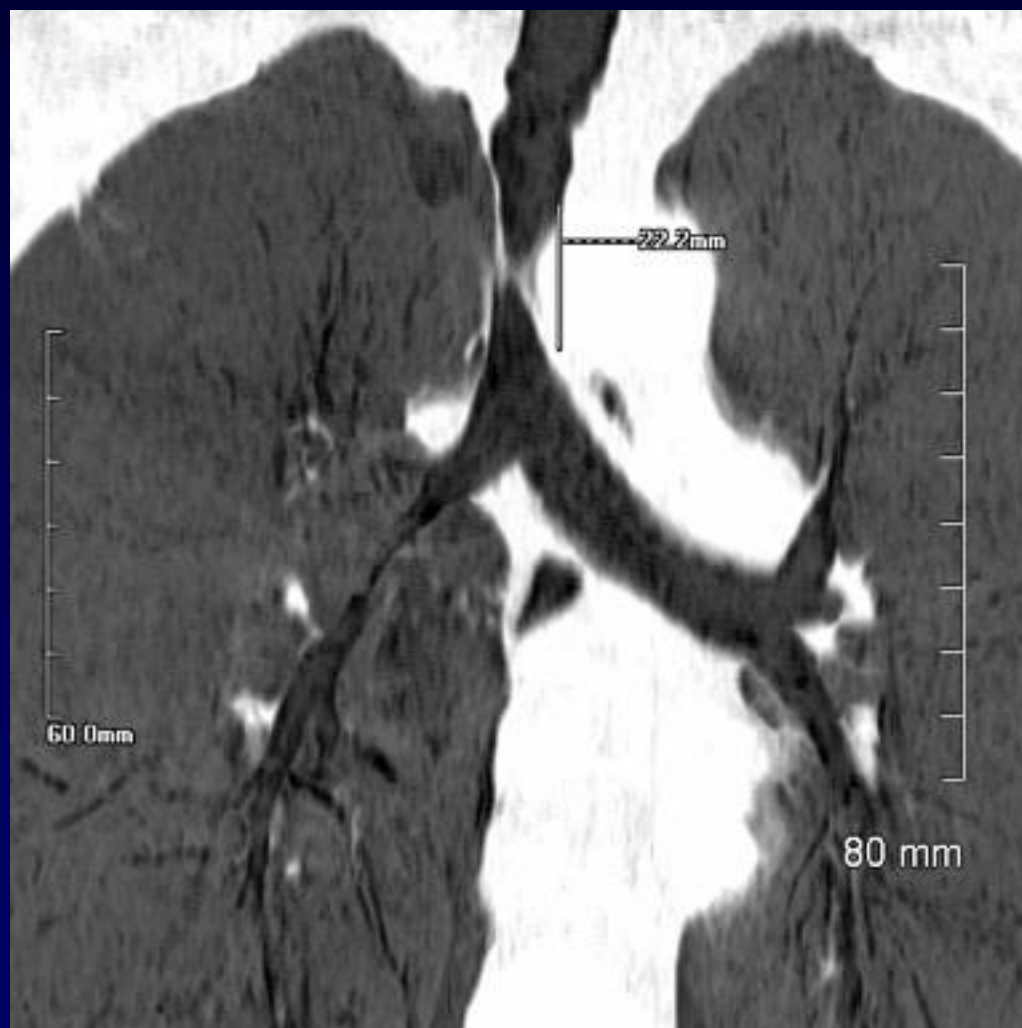



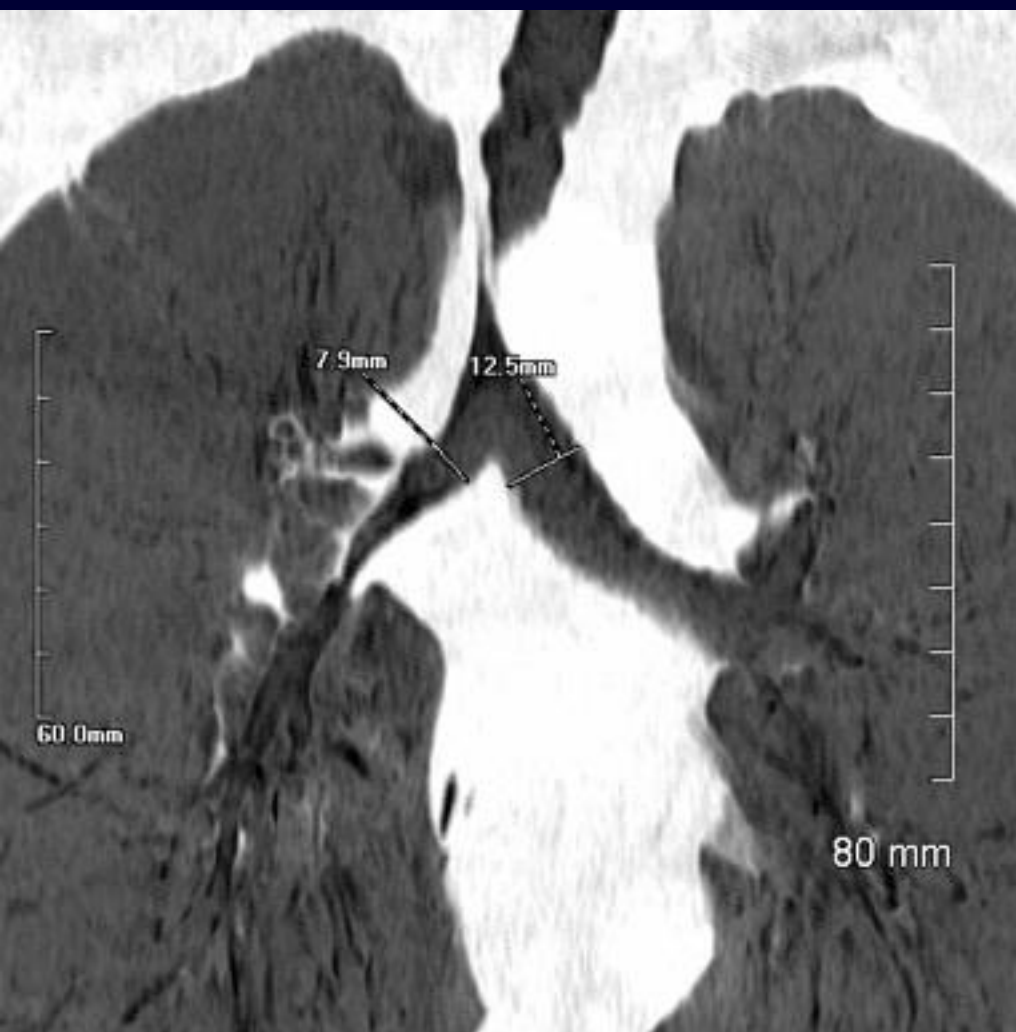

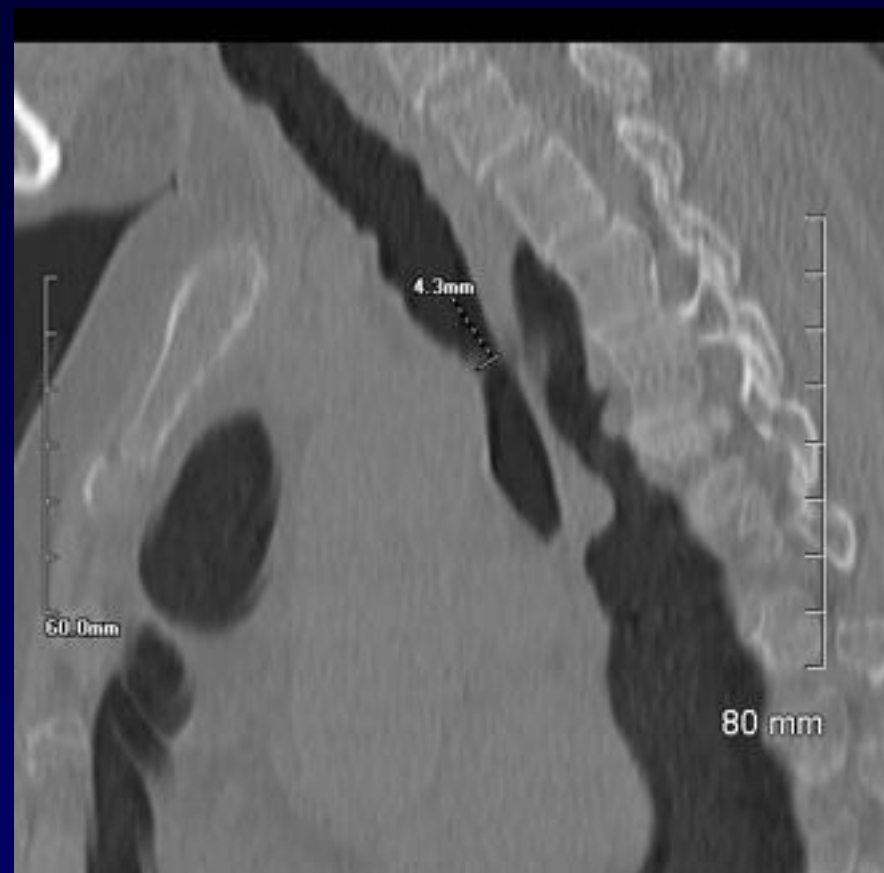

DIAGNOSTIC ?



Diagnostic

**Sténoses trachéale
et bronchiques post- tuberculeuses**

**Spasticité secondaire
(tuberculomes calcifiés)**

